

C A S E R E P O R T

A giant keratoacanthoma of the cheek

Edoardo Pica Alferi, Andrea Sisti, Giuseppe Nisi, Cesare Brandi, Luca Grimaldi, Carlo D'Aniello

Division of Plastic and Reconstructive Surgery, Department of Medicine, Surgery and Neuroscience, University Hospital "Santa Maria alle Scotte", University of Siena, Siena, Italy

Summary. Keratoacanthoma (KA) is a cutaneous tumor arising on sun-exposed skin and characterized by self-limiting growth and involution. We reported a case of a 92-year-old man presented a 4.5x3.5 cm nodular lesion with a central keratin-filled crater on his left cheek. We performed surgical excision and histopathological examination revealed a keratoacanthoma with perineural invasion. A close follow-up was carried out. (www.actabiomedica.it)

Key words: keratoacanthoma, skin cancer, squamous cell carcinoma

Introduction

The nonmelanoma skin cancers (NMSCs) most frequently diagnosed are basal cell carcinoma (BCC) and squamous cell carcinoma (SCC) (1).

Cutaneous SCC represents an uncontrolled growth of abnormal keratinocytes, arising on sun-exposed skin (2). The precancerous lesion is actinic keratosis (AK), a keratinocyte-derived precursor found predominantly in fair-skinned people, which can advance to SCC in situ, invasive SCC and finally to metastatic SCC (3).

Keratoacanthoma (KA) is a cutaneous neoplasia arising on sun-exposed surfaces and characterized by self-limiting growth and involution. The life cycle consists of three distinct stages (proliferative, stabilization and involutional) and takes about 4 to 6 months (4). The differential diagnosis between this neoplasia and SCC is a challenge due to their similar appearance.

Case Report

A 92-year-old man presented a nodular lesion with a central keratin-filled crater on his left cheek.

His daughter reported it appeared about 2 months before as a small nodule and increased in size with fast growth. He was previously visited by a dermatologist who suggested surgical excision.

Physical examination revealed a 4.5x3.5 cm skin horn lesion: crateriform architecture filled with a keratin plug, which gave conical projection, no signs of inflammation in peripheral skin and painless (Figure 1a and 1b). There were no palpable regional lymph nodes.

The lesion was excised under local anesthesia and the skin loss was repaired with local advancement flaps. Histopathological examination revealed a "keratoacanthoma-type squamous cell carcinoma" (or only "keratoacanthoma") with perineural invasion.

During postoperative follow-up of 6 months, no recurrence was noted (Figure 1c).

Discussion

Exophytic lesions with a central keratin-filled crater are difficult to diagnose clinically (5). Keratoacanthoma and squamous cell carcinoma shares some features so they cannot be confidently differentiated by dermoscopy (6).

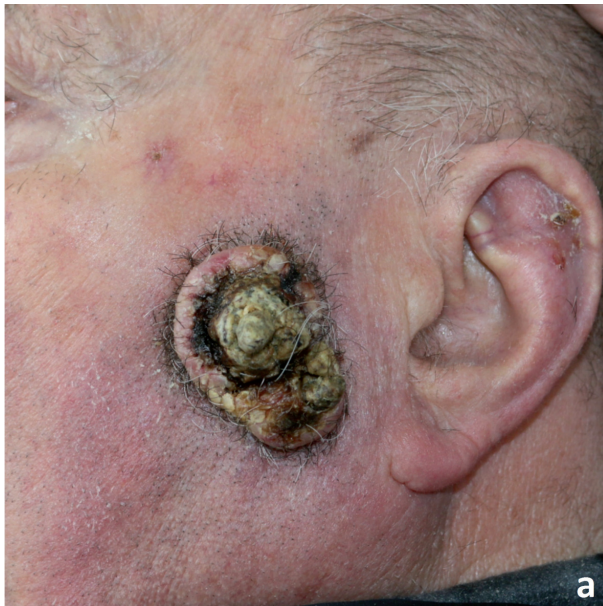

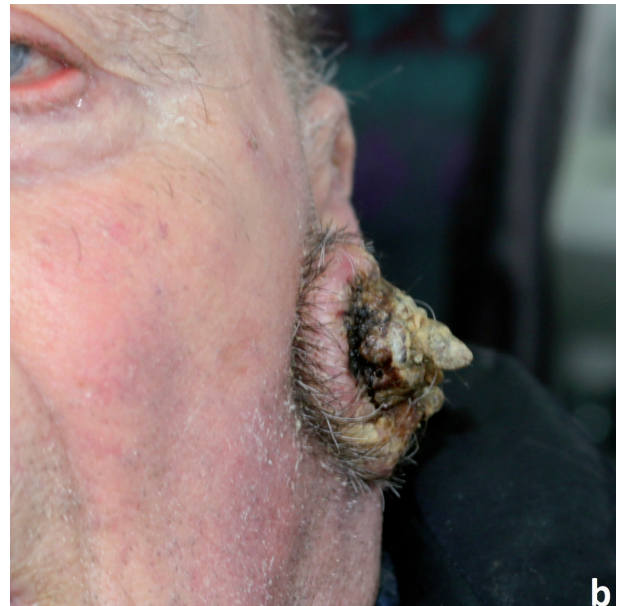

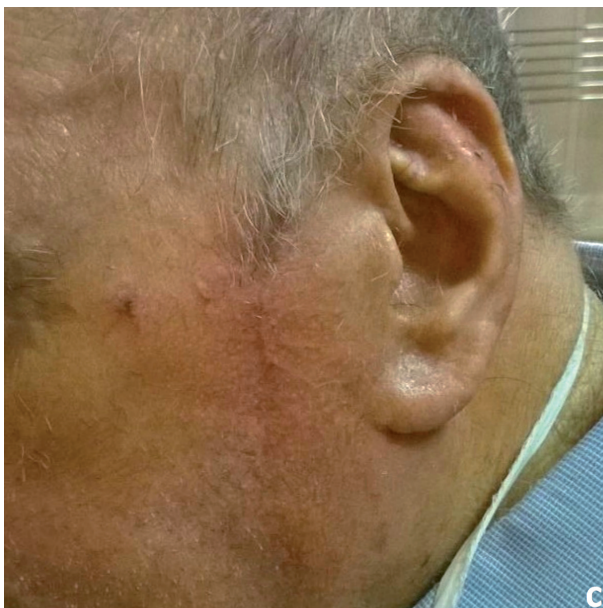

Figure 1. Preoperative and postoperative pictures. a) and b): Keratoacanthoma: a 4.5x3.5 cm skin horn lesion with crateriform architecture filled with a keratin plug and no signs of inflammation in peripheral skin; c: Postoperative image

Histopathological diagnosis allows to classify epithelial crateriform tumors into seven types: crateriform verruca, crateriform seborrheic keratosis, keratoacanthoma (KA), KA with a conventional squamous cell carcinoma (SCC) component (KA-like SCC and KA with malignant transformation), crateriform Bowen's disease, crateriform SCC arising from solar keratosis and crater form of infundibular SCC (7).

Whether KA is benign or malignant is controversial: it can be classified as a benign self-limited squamous proliferation (8), or as a type of well differentiated squamous cell carcinoma (SCC) capable of spontaneous regression (9).

KA is usually solitary but can be multiple (10). It is assumed to originate from the hair follicle: KA exhibits markers corresponding with those found in the follicular isthmus and infundibulum. Its life cycle with proliferative, mature and involutinal phases mimics the hair cycle (11).

Perineural invasion of keratoacanthoma is rare (12). Keratoacanthomas of head and neck with perineural invasion have a greater potential for aggressiveness: their spread into the mimic muscles, cranial nerves or sinus cavernosus, local recurrences, metastases in the parotis gland and regional lymph nodes have been reported in literature (13). When perineural invasion is extended, the prognosis can correspond to that of squamous cell carcinoma with perineural infiltration, so a closer follow-up of the patient is recommended (12-14).

Conflict of interest: Each author declares that he or she has no commercial associations (e.g. consultancies, stock ownership, equity interest, patent/licensing arrangement etc.) that might pose a conflict of interest in connection with the submitted article

References

1. Dye K, Saucedo M, Raju D, Aydin N. A common cancer in an uncommon location: A case report of squamous cell carcinoma of the nipple. *International journal of surgery case reports* 2017; 36: 94-7.
2. Yesantharao P, Wang W, Ioannidis NM, Demehri S, Whittemore AS, Asgari MM. Cutaneous squamous cell cancer (cSCC) risk and the human leukocyte antigen (HLA) system. *Human immunology* 2017; 78(4): 327-35.
3. Ratushny V, Gober MD, Hick R, Ridky TW, Seykora JT. From keratinocyte to cancer: the pathogenesis and modeling of cutaneous squamous cell carcinoma. *The Journal of clinical investigation* 2012; 122(2): 464-72.
4. Watanabe IC, Magalhaes RF, de Moraes AM, et al. Keratoacanthoma and Keratoacanthoma-Like Squamous Cell Carcinoma: Similar Morphology but Different Pathogenesis. *Medicine* 2015; 94(23): e934.
5. Misago N, Inoue T, Koba S, Narisawa Y. Keratoacanthoma and other types of squamous cell carcinoma with crateriform architecture: classification and identification. *The Journal of dermatology* 2013; 40(6): 443-52.
6. Rosendahl C, Cameron A, Argenziano G, Zalaudek I, Tschandl P, Kittler H. Dermoscopy of squamous cell carcinoma and keratoacanthoma. *Archives of dermatology* 2012; 148(12): 1386-92.
7. Ogita A, Ansai SI, Misago N, Anan T, Fukumoto T, Saeki H. Histopathological diagnosis of epithelial crateriform tumors: Keratoacanthoma and other epithelial crateriform tumors. *The Journal of dermatology* 2016; 43(11): 1321-31.
8. Mandrell JC, Santa Cruz D. Keratoacanthoma: hyperplasia, benign neoplasm, or a type of squamous cell carcinoma? *Seminars in diagnostic pathology* 2009; 26(3): 150-63.
9. Beham A, Regauer S, Soyer HP, Beham-Schmid C. Keratoacanthoma: a clinically distinct variant of well differentiated squamous cell carcinoma. *Advances in anatomic pathology* 1998; 5(5): 269-80.
10. Wu TP, Miller K, Cohen DE, Stein JA. Keratoacanthomas arising in association with prurigo nodules in pruritic, actinically damaged skin. *Journal of the American Academy of Dermatology* 2013; 69(3): 426-30.
11. Kwiek B, Schwartz RA. Keratoacanthoma (KA): An update and review. *Journal of the American Academy of Dermatology* 2016; 74(6): 1220-33.
12. Schuurmann M, Ponitzsch I, Simon JC, Ziemer M. Don't miss the base - keratoacanthoma-type squamous cell carcinoma with perineural invasion during BRAF inhibitor therapy for melanoma. *Journal der Deutschen Dermatologischen Gesellschaft = Journal of the German Society of Dermatology: JDDG* 2015; 13(12): 1279-81.
13. Basoglu Y, Metze D, Nashan D, Stander S. Keratoacanthoma with perineural invasion: an indicator for aggressive behavior? *Journal der Deutschen Dermatologischen Gesellschaft = Journal of the German Society of Dermatology: JDDG* 2008; 6(11): 952-5.
14. Petrie M, Eliezri Y, Campanelli C. Keratoacanthoma of the head and neck with perineural invasion: incidental finding or cause for concern? *Dermatologic surgery : official publication for American Society for Dermatologic Surgery [et al]* 2010; 36(7): 1209-13.

Received: 9 June 2018

Accepted: 11 July 2018

Correspondence:

Edoardo Pica Alfieri, MD

Division of Plastic and Reconstructive Surgery

Department of Medicine, Surgery and Neuroscience

University Hospital "Santa Maria alle Scotte"

University of Siena, Siena, Italy

E-mail: edoardo.picaalfieri@gmail.com